

Medical Quiz

Saeed Alhindi, MD, CABS, FRCSI*

A 7-year-old male patient presented with abdominal pain after swallowing a foreign body for 2 days. The patient had a plain abdominal X-ray. Look at the figure below and answer the following questions.



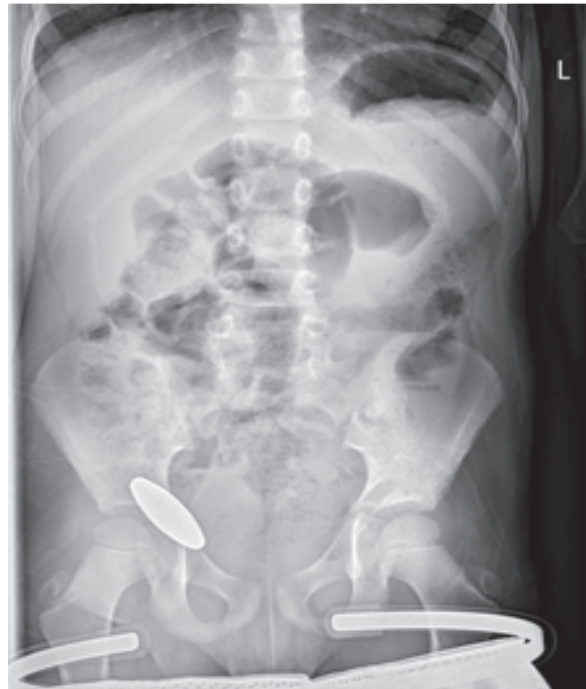

- Q1. Describe the findings in the figure.
- Q2. Mention two complications related to this foreign body.
- Q3. What is the management of this patient?

Answers on page 133

* Assistant Professor, Arabian Gulf University
Consultant Pediatric Surgeon, Salmaniya Medical Complex
P.O. Box 12
Kingdom of Bahrain
E-mail: sjalhindi@yahoo.com, sjalhindi@gmail.com