

Medical Quiz

Saeed Alhindi, MD, CABS, FRCSI*

A one-month-old infant born with a history of central abdominal swelling was discovered immediately after birth. No history of trauma, fever or vomiting. Look at the figures below and answer the following questions:



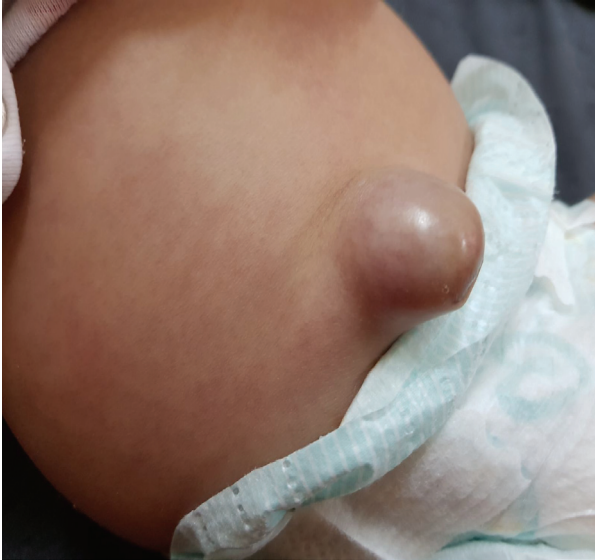

Figure 1



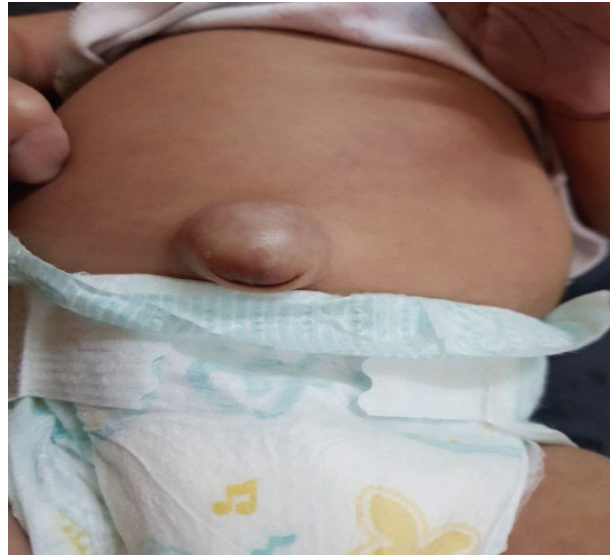

Figure 2

- Q.1: Describe the findings in the figures.
- Q.2: What is the most likely diagnosis?
- Q.3: What is the natural history of this condition?

Answers on page 69

* Assistant Professor, Arabian Gulf University
Consultant Pediatric Surgeon
Department of Pediatrics
Salmaniya Medical Complex
P.O. Box 12, Manama
The Kingdom of Bahrain
E-mail: sjalhindi@gmail.com