

Medical Quiz

Saeed Alhindi, MD, CABS, FRCSI*

One-hour-old male infant is a product of normal vaginal delivery, born at Salmaniya Medical Complex. Prenatal ultrasound is showing polyhydramnios.



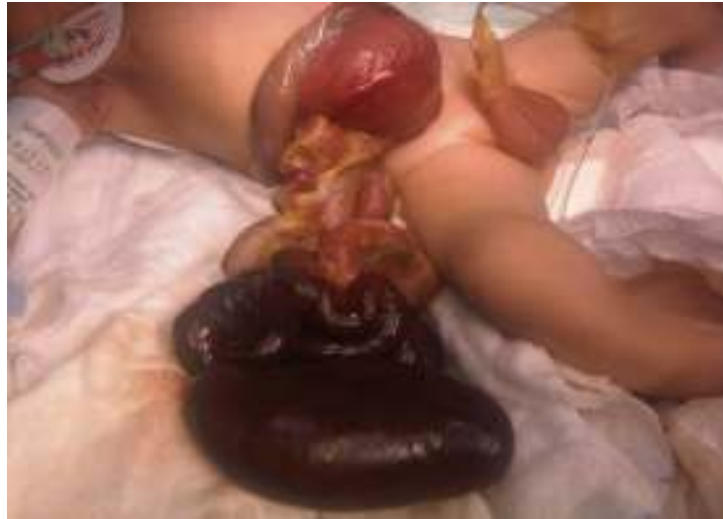

Examine the picture of the infant above and answer the following questions.

- Q1.** Describe the findings.
- Q2.** Mention one associated intestinal anomaly in this case.
- Q3.** What is the diagnosis?

Answers on page No.....

* Assistant Professor, Arabian Gulf University
Senior Consultant Pediatric Surgeon
Salmaniya Medical Complex
Kingdom of Bahrain
Email: sjalhindi@yahoo.com