

## **MEDICAL QUIZ**

Saeed Alhindi, MD, CABS, FRCSI\*

One year old male patient presented with neck swelling since birth. The swelling increased in size with time. There is no history of trauma, fever or weight loss.

Examine the figure below and answer the following questions.



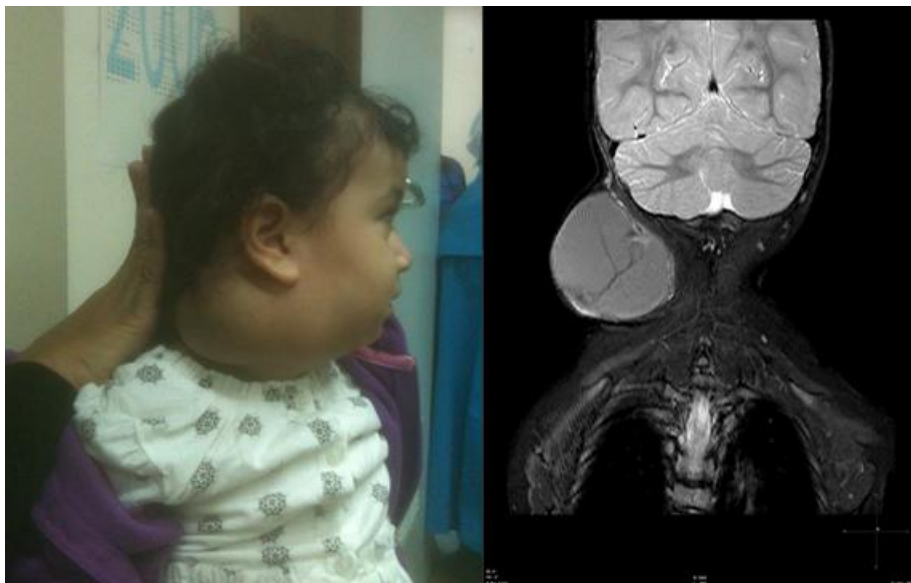

**Q1.** Describe the findings after inspecting the neck of this patient.

**Q2.** Mention the radiological test in this case and describe the findings.

**Q3.** What is the most likely diagnosis?

Answers on page No.52

---

\*Assistant Professor in AGU  
Consultant Pediatric Surgeon  
Salmaniya Medical Complex  
Kingdom of Bahrain  
Email: sjalhindi@gmail.com