

# MEDICAL QUIZ

Akbar M Mohammad MD, FAAP

Patients in figure 1 and 2 were admitted to the hospital for gastroenteritis but on P E these skin findings were obvious.



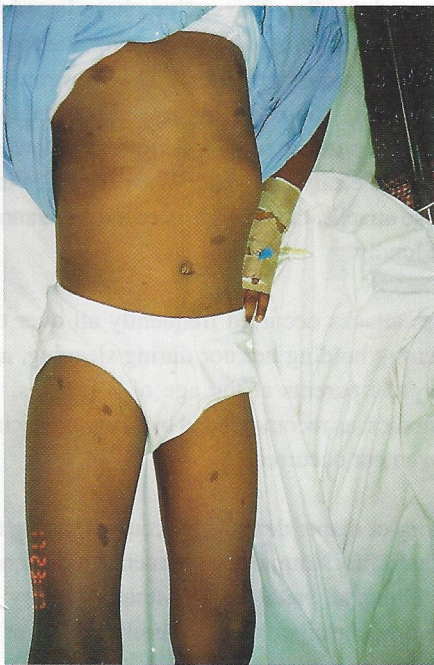

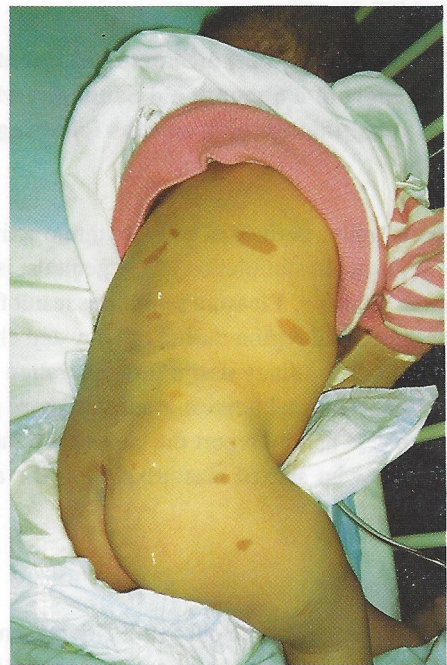

- Q 1. What do we call these skin findings ?
- Q 2. Are they found in normal individuals ?
- Q 3. When do we consider them abnormal and what is their significance ?

Answers on page 31