

# MEDICAL QUIZ

Akbar M Mohammad MD, FAAP

A 10-year-old girl who was previously well, woke up one morning with the findings shown in Figures 1 and 2. She was running a low grade fever and complained of abdominal pain. There is history of a similar happening

in the patient and other family members. She responded well to the treatment given and was discharged on the second day.



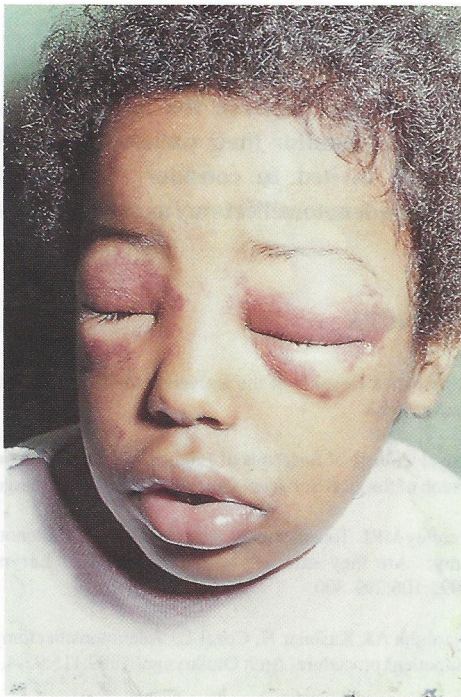

**Figure 1**



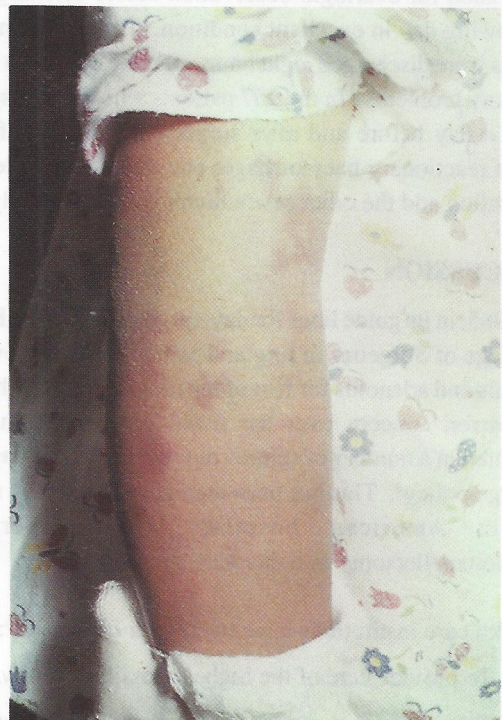

**Figure 2**

- Q 1. What is your clinical differential diagnosis ?
- Q 2. What is the most likely diagnosis ?
- Q 3. What could the aetiology be ?
- Q 4. What is your line of management ?

Answers on page 61