

Medical Quiz

*Saeed Al Hindi, MD, CABS, FRCSI

A four-year-old male patient presented with right-side scrotal swelling of one year duration. No history of trauma or fever. The swelling has increased over time.

Look at the figure below and answer the following questions.



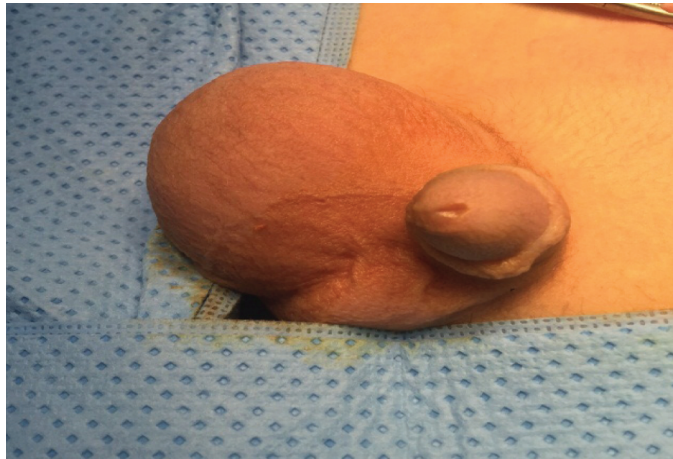

- Q1. Describe the findings in the figure.
- Q2. Mention two differential diagnosis.
- Q3. What is the management?

Answers on page 281

* Assistant Professor, AGU
Consultant Pediatric Surgeon
Department of Surgery
Salmaniya Medical Complex
Kingdom of Bahrain
E-mail: sjalhindi@gmail.com