

Medical Quiz

Saeed Alhindi, MD, CABS, FRCSI*

A one-week-old male baby presented with skin redness around the genitals after two hours of circumcision procedure. The skin changes were increasing in size and associated with high-grade fever.

Look at the figures below and answer the following questions:



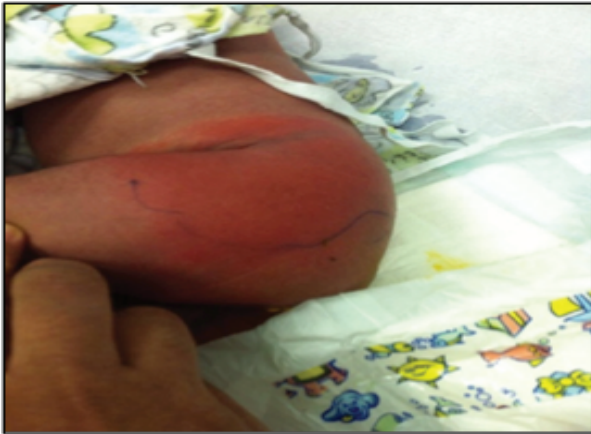

Figure 1



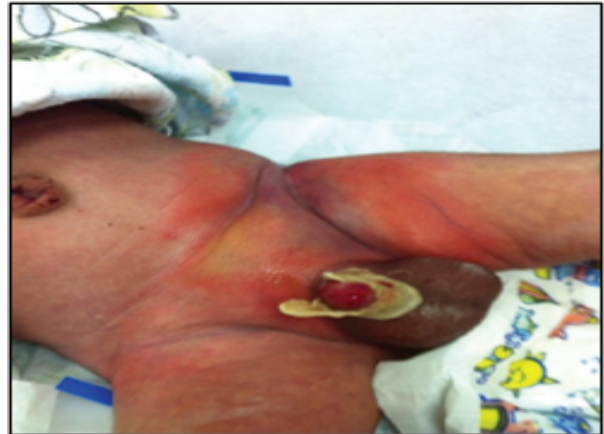

Figure 2

- Q1. Describe the findings in the figures.
Q2. What are the principles of management?
Q3. What is the diagnosis?

Answers on page 134

* Assistant Professor, Arabian Gulf University
Consultant Pediatric Surgeon
Department of Pediatrics
Salmaniya Medical Complex
P.O. Box 12, Manama
The Kingdom of Bahrain
E-mail: sjalhindi@gmail.com