Medical Quiz

Saeed Alhindi, MD, CABS, FRCSI*

A full-term male baby is born with abnormal abdominal wall swelling. Look at the figure below and answer the following questions.

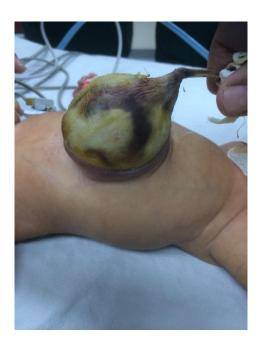

- Q1. Describe the findings in the picture.
- Q2. Mention three associated anomalies with this condition.
- Q3. What is the diagnosis?

Answers on page No.....

* Assistant Professor, AGU Consultant Pediatric Surgeon Department of Surgery Salmaniya Medical Complex Kingdom of Bahrain Email: sjalhindi@gmail.com