A Rare Late Presentation of Os-Odontoideum with Severe Progressive Myelopathy

Omar I. Aljeeran, MD, BSc* Khaled Muqla Al Kuwari, MBBCh, AFRCSI, MRCSI** Talal A. Almayman, MD, MBBS, EBNS*** Ahsan J. Butt, MBBS, FRCSEd, FRCS****

Os odontoideum is a rare condition, first described in the 19th century. It is an independent ossicle of variable size separated from the hypoplastic dens. It is classified into two anatomic types, dystopic and orthotopic. The condition is commonly seen in males in their second and third decades, and may be found incidentally or manifests as cervical myelopathy. Descriptions of the causes, natural history, optimal management, and surgical interventions are limited and a subject of debate.

We report a fifty-seven-year-old female who presented with features of severe progressive cervical myelopathy and severe neck pain, dizziness, and gait imbalance. Imaging revealed os odontoideum with myelomalacia. She underwent C1-C2 closed reduction and posterior fusion using Goel and Harms technique. Symptomatic improvement in terms of pain and balance was observed postoperatively and during follow-up.

Bahrain Med Bull 2018; 40(1): 46 - 48

Os odontoideum was first described in the late 19th century by Giacomini, who found that it is associated with craniovertebral junction instability; it is an abnormality of the cervical axis characterized by an independent ossicle, which might be variable in size^{1,2}.

"Os odontoideum" is a Latin term for "a tooth-like bone". Fielding et al classified os odontoideum into dystopic and orthotopic, based on the relationship of the odontoid process to the axis and the clivus³. The ossicle is identified as orthotopic when it is located at its normal position posterior to the anterior arch of C1 and dystopic when it is located in a displaced position and usually fused with the basion. The small odontoid process is separated from the ossicle which is usually lying cranial to the superior facets of C2¹.

The synchondrosis that separates the dens and the base of C2 usually fuses at the age of 3 years. The ossiculum terminale, which is the tip of the odontoid process., starts appearing on plain radiographs at the same age comprising the secondary ossification center and fuses with the dens at the age of 12 years⁴.

The debate on the etiology of os odontoideum remains yet unsettled. It was believed in the past to be a congenital anomaly due to failure of fusion. The hypothesis was supported by the finding of a familial form of the condition in identical twins with no traumatic history. However, most scholars nowadays support the hypothesis of a posttraumatic phenomenon representing the

*	Resident
**	Consultant
	Department of Orthopedics
***	Consultant
	Department of Neurosurgery
****	Consultant
	Department of Orthopedics
	King Hamad University Hospital
	The Kingdom of Bahrain
	E-mail: omar.aljeeran@khuh.org.bh

condition due to a previous odontoid synchondrosis fracture that did not achieve union⁵.

Os odontoideum is commonly seen in males in their second and third decades⁶. Patients with this condition may be asymptomatic or symptomatic of a wide range of neurological deficits and vascular insults³.

Descriptions of the presentation, optimal management, and surgical interventions for os odontoideum are limited and controversial.

The aim of this presentation is to report a dystopic ossicle and to emphasize the widely variable natural history of this condition and to discuss the management options currently preferable.

THE CASE

A fifty-seven-year-old female presented with progressive cervical and sub-occipital pain radiating to both shoulders and upper arms for the past year. The pain was associated with progressive gait imbalance and dizziness. There was no history of trauma.

Examination revealed spastic gait, severe midline tenderness of the neck, painful cervical range of motion, positive Lhermitte's sign, bilateral upper and lower limb hyperreflexia with clonus, positive Babinski sign, positive Hoffman's test, and inverted brachioradialis reflex. No motor weakness was found. Plain radiographs of the cervical spine along with flexion and extension views revealed the presence of os odontoideum (dystopic type), see figure 1 (A-D). Further imaging revealed significant thinning of the spinal cord (2 mm) and high signal within the cord consistent with myelomalacia, see figure 2 (A-C).

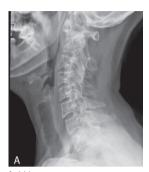

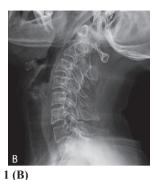

1 (A)

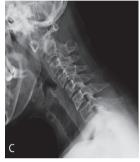

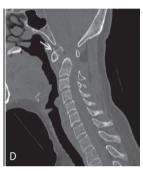

1 (C)

1 (D)

Figure 1: (A) Lateral Cervical Radiograph (B) Extension Cervical Radiograph (C) Flexion Cervical Radiograph (D) Sagittal View of Cervical Spine CT Showing Dystopic Type of Os Odontoideum (Arrow) Where the Dens is Fused to the Anterior Ring of C1

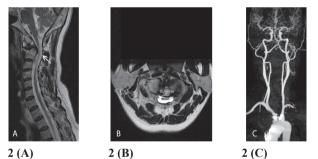

Figure 2: (A) T2 Cervical MRI – Sagittal View Showing Myelomalacia (B) T2 Cervical MRI – Axial View Showing Thinning of the Spinal Cord (2.2x10.4 mm) (C) CT Angiography

Intraoperative, the patient underwent oral fiberoptic intubation and was positioned prone by logrolling with the head positioned on Mayfield headrest. Under fluoroscopic guidance, closed reduction of C1-C2 achieved. Subsequently, a midline incision was made, and she underwent instrumented C1-C2 fusion according to Goel and Harms technique with posterior decortication and application of allograft, see figure 3. The patient tolerated the procedure with no perioperative complications or postoperative new neurological deficit.

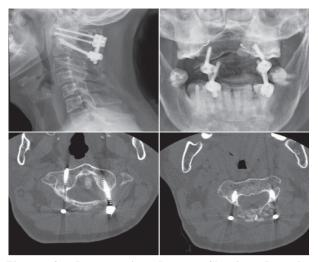

Figure 3: Postoperative Images Showing Posterior Instrumented C1-C2 Fusion According to Goel and Harms Technique

The postoperative period was uneventful. The patient was kept on a hard cervical collar and started mobilization the next day. Six months postoperatively, the patient's pain had decreased significantly, her dizziness and numbness subsided, and her gait improved with persistence of clonus and hyperreflexia.

DISCUSSION

Studies revealed supporting evidence that symptomatic patients with os odontoideum associated with radiological or clinical instability should undergo surgical fusion^{5,9}. Asymptomatic patients can be managed conservatively provided there is regular clinical and radiological follow-up. Such patients should be aware of the possibility of disease progression and neurological deterioration even with minor trauma. Therefore, strict avoidance of contact sports should be advised⁵.

In 1968, Greenberg et al classified atlantoaxial dislocation as reducible (RAAD) or irreducible (IAAD). This classification is mandatory because the surgical strategy in the management of os odontoideum is quite different in the case of reducible relative to irreducible atlantoaxial instability⁷.

Special considerations should be taken when managing os odontoideum operatively; unlike cases of recent odontoid fractures, direct anterior screw fixation is found to be associated with significantly lower rate of fusion; therefore, contraindicated in cases of os odontoideum¹⁰. Nevertheless, anatomical variations of the vertebral artery should be excluded prior to surgery by performing CT angiography or magnetic resonance arteriography¹¹.

As performed in our case, the principle of treating reducible atlantoaxial dislocation (RAAD) is reduction followed by posterior atlantoaxial osteosynthesis fixation and arthrodesis¹².

In cases of irreducible atlantoaxial dislocation (IAAD), the treatment goal is to protect the cervicomedullary structures from further compression and to relieve the current cord compression. In such cases where the deformity is irreducible, cord decompression can be achieved through two different strategies: resecting the compressive pathology, or by releasing C1-C2 facet joints anteriorly or posteriorly. The decompression should be followed by stable internal fixation and fusion¹².

Current clinical and radiological outcomes of surgical treatment of os odontoideum indicate that Goel and Harms fusion, which was used in our case, is considered a sound option for posterior C1-C2 arthrodesis in adults and even pediatric cases of os odontoideum^{13,14}.

The range of cervical rotation decreases by approximately 40%–50% following atlantoaxial fusion. Older adults usually adapt well to this decrease. Nevertheless, avoiding serious complications of the neural and vascular compression weighs out such outcome⁵.

As implemented in the reported case, the current advancements in contemporary segmental screw fixation methods improved surgical outcome regarding fusion rates and C1-C2 stability. These advancements also allowed us to avoid halo-vest immobilization which helped to improve postoperative rehabilitation¹⁵.

CONCLUSION

Os odontoideum is a cervical spine anomaly that has a variable natural history, a wide range of presentation and a controversial etiology that may necessitate future work to improve evidence. Multiple radiological modalities are necessary to guide the treatment, although plain radiographs are usually diagnostic. Surgical stabilization is the management option of choice in symptomatic patients with evidence of myelomalacia. The surgical advancements in treating os odontoideum have significantly improved the outcome and eliminated the need of postoperative brace stabilization.

Author Contribution: All authors share equal effort contribution towards (1) substantial contributions to conception and design, acquisition, analysis and interpretation of data; (2) drafting the article and revising it critically for important intellectual content; and (3) final approval of the manuscript version to be published. Yes.

Potential Conflicts of Interest: None.

Competing Interest: None.

Sponsorship: None.

Acceptance Date: 22 December 2017.

Ethical Approval: Approved by Research and Ethics Committee, King Hamad University Hospital, Bahrain.

REFERENCES

- Arvin B, Fournier-Gosselin MP, Fehlings MG. Os Odontoideum: Etiology and Surgical Management. Neurosurgery 2010; 66(3 Suppl):22-31.
- Perrini P, Montemurro N, Iannelli A. The Contribution of Carlo Giacomini (1840-1898): The Limbus Giacomini and Beyond. Neurosurgery 2013; 72(3):475-81; discussion 481-2.
- Fielding JW, Hensinger RN, Hawkins RJ. Os Odontoideum. J Bone Joint Surg Am 1980; 62(3):376-83.
- Menezes AH. Craniocervical Developmental Anatomy and its Implications. Childs Nerv Syst 2008; 24(10):1109-22.
- Klimo P Jr, Coon V, Brockmeyer D. Incidental Os Odontoideum: Current Management Strategies. Neurosurg Focus 2011; 31(6):E10.
- Rahimizadeh A, Rahimizadeh A. Os Odontoideum: Review Article. Orthop Res Traumatol Open J 2016; 2(1):6-28.
- 7. Greenberg AD. Atlanto-Axial Dislocations. Brain 1968; 91(4):655–684.
- Goel A, Kulkarni AG, Sharma P. Reduction of Fixed Atlantoaxial Dislocation in 24 Cases: Technical Note. J Neurosurg Spine 2005; 2(4):505-9.
- Sanoussi S, Rachid S, Sani CM, et al. Rachipagus: A Report of Two Cases - Thoracic and Lumbar. J Surg Tech Case Rep 2010; 2(1):27-9.
- Apfelbaum RI, Lonser RR, Veres R, et al. Direct Anterior Screw Fixation for Recent and Remote Odontoid Fractures. J Neurosurg 2000; 93(2 Suppl):227-36.
- Yamazaki M, Koda M, Aramomi MA, et al. Anomalous Vertebral Artery at the Extraosseous and Intraosseous Regions of the Craniovertebral Junction: Analysis by Three-Dimensional Computed Tomography Angiography. Spine (Phila Pa 1976) 2005; 30(21):2452-7.
- Goel A, Shah A. Facetal Distraction as Treatment for Single- and Multilevel Cervical Spondylotic Radiculopathy and Myelopathy: A Preliminary Report. J Neurosurg Spine 2011; 14(6):689-96.
- Bourdillon P, Perrin G, Lucas F, et al. C1-C2 Stabilization by Harms Arthrodesis: Indications, Technique, Complications and Outcomes in a Prospective 26-Case Series. Orthop Traumatol Surg Res 2014; 100(2):221-7.
- Heuer GG, Hardesty DA, Bhowmick DA, et al. Treatment of Pediatric Atlantoaxial Instability with Traditional and Modified Goel-Harms Fusion Constructs. Eur Spine J 2009; 18(6):884-92.
- Grob D, Jeanneret B, Aebi M, et al. Atlanto-Axial Fusion with Transarticular Screw Fixation. J Bone Joint Surg Br 1991; 73(6):972-6.