

Medical Quiz

Safaa Al Khawaja, MD, CABS, FRCSI*

A twenty-seven -old female presented with left sided chest pain of three months duration. No any other associated symptoms. The patient had the following CXR; look at the figures below and answer the following questions:



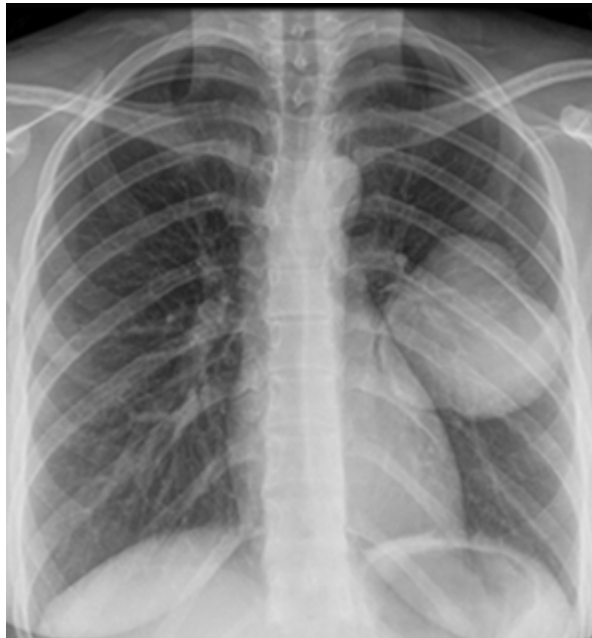

Figure 1

- Q1. Identify the abnormal radiological finding in the attached CXR
- Q2. What is the most likely diagnosis?
- Q3. How to confirm the diagnosis ?
- Q4. What is the recommended treatment for this disease ?

Answers on page 628

*Senior Consultant Infection Disease Unit
Head of Infectious Diseases Unit, Salmaniya Medical Complex, Ministry of Health
Kingdom of Bahrain.
E-mail: Safaaalkhawaja@gmail.com