Late Presentation of Ovarian Torsion

Haifa A Al-Turki, MBBS, ABOG, SSC*

Ovarian Torsion (OT) is a gynecological emergency that requires quick recognition and prompt treatment to save the ovary in females of reproductive age. When the torsion occurs in the right ovary, the symptoms may be confused with the appendix. In our patient, right sided ovarian torsion was suspected as appendicitis. After 17 hours of delay, instead of removal of the ovary, de-torsion and preservation of the ovary was done despite that part of the ovary and the fallopian tube were ischemic, edematous and appeared necrotic. On follow-up, signs, symptoms and ultrasound suggested that the ovary survived. This case highlights that delayed de-torsion of adnexa has a place in the management of adnexal torsion.

*Associate Professor

Consultant of Infertility and Reproductive Medicine Department of Obstetrics and Gynecology College of Medicine University of Dammam King Fahd University Hospital AlKhobar, Saudi Arabia

Email: drhturki@hotmail.com

Torsion of the ovary or fallopian tube is a gynecological emergency which necessitates early recognition of the condition and prompt surgical intervention. Any part of adnexal structure could be involved in the process, but the success of the management lies in the timely recognition¹. Adnexal torsion occurs in about 2.7% of women of all ages². As the symptoms of lower abdominal pain are non specific, patients with OT have been diagnosed as urinary tract infection, appendicitis and pelvic lymph adenitis. It was suggested that ultrasonography and Doppler is unreliable and has a limited role; laparoscopy is probably the only investigation with 100% confirmation of the condition^{3,4}.

Mage et al, through laparoscopy, successfully attempted de-torsion of the adnexa after making early diagnosis of the torsion in order that the ovary and fallopian tubes could be saved⁵. The normal duration for any organ and soft tissue to survive is 6-8 hours of complete vascular interruption.

The aim of this report is to present a case of de-torsion which was successfully managed after 17 hours delay.

THE CASE

A twenty-eight-year-old nulliparous woman presented to the emergency room in the luteal phase of her regular 28-day menstrual cycle with vomiting and sudden onset of right iliac fossa pain of 5 hours duration. She had no history of similar complaints. The pain had started abruptly. Her temperature was 36.6°C, pulse was 75/minute and blood pressure was 120/80 mmHg.

Clinical examination showed that the right iliac fossa was tender but without rebound tenderness. A tentative diagnosis of acute appendicitis was made. Her complete blood picture showed only leukocytosis of 11,200/cumm and hemoglobin of 12.5g/dl. During the next 6 hours, the pain continued to increase in intensity but no emesis. She was single and had no gynecology and urinary complaints. Pelvic ultrasound showed the right ovary was enlarged and with multicystic appearance, see figure 1. Doppler ultrasound showed diminished blood supply, see figure 2. The left ovary was normal. Laparoscopy showed that the right ovary was edematous, dusky, measuring 7x4 cm completely torted at the pedicle with few hemorrhagic spots. The appendix and other intra-abdominal structures appeared normal. De-torsion of the ovary was successful; the right ovary appeared gaining the normal coloration.

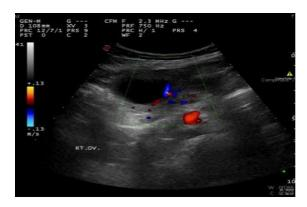

Figure 1: Ultrasound of the Right Ovary which is Enlarged, Edematous and Multiple Areas of Infarction

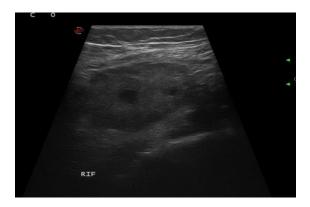

Figure 2: Transabdominal Ultrasound with Color Doppler Shows Interval Regression in Size of the Ovary with Reduced Peripheral Vascularity and Decreased Arterial Flow Around

The postoperative period was uneventful and she was discharged after normal ultrasound and Doppler. On follow-up, she had no complaints and clinically, there was no abdominal and pelvic tenderness. Ultrasound showed normal looking right ovary size. She was warned that she is at risk of torsion of the adnexa.

DISCUSSION

Our case highlights two issues: (1) ultrasound with or without computerized tomography still has a place in the diagnosis of adnexal torsion and (2) even in delayed diagnosis, an attempt to detorsion could be performed.

No age limit for adnexal torsion to occur but most commonly it occurs in the 20-30 years age group⁶. The clinical diagnosis of ovarian torsion still remains difficult because the signs and symptoms are similar and confusing with acute appendicitis, renal colic and in married women with an ectopic pregnancy. We believe that in women of reproductive age with lower abdominal pain, the diagnosis of adnexal torsion should be ruled out early.

In our patient, ectopic pregnancy was not a differential diagnosis as she was single and other parameters of renal cause of lower abdominal pain were negative. Despite that, the ultrasound showing abnormal finings of over 90% in patients with adnexal torsion, ultrasound was delayed in our patient for over 12 hours. Webb et al reported that the appearance of ultrasound depends on the duration of the ischemia of the adnexa due to torsion^{6,7}. Ultrasound Color Doppler Sonography (CDS) was used to assess ovarian vascular supply and to evaluate ovarian viability. An ultrasound should be done for females with acute lower abdominal pain to rule out adnexal torsion before other conditions are considered.

The historical treatment of adnexal torsion is removal of the necrotic appearing ovary with the affected fallopian tube. Studies reported that untwisting of the adnexa should be an initial option despite the dusky looking ovary. The ovarian salvage is reported to be less than 16% ^{8,9}. Recently, Parelkar et al reported that de-torsion was successful in 13 cases ¹⁰.

CONCLUSION

Our case highlights that early interventions with laparoscopy de-torsion could make the important difference between survival of the ovary and loss which is of great importance to the fertility of young women.

Author Contribution: All authors share equal effort contribution towards (1) substantial contributions to conception and design, acquisition, analysis and interpretation of data; (2) drafting the article and revising it critically for important intellectual content; and (3) final approval of the manuscript version to be published. Yes.

Potential Conflicts of Interest: None.

Competing Interest: None. **Sponsorship:** None.

Submission Date: 18 June 2014. **Acceptance Date:** 17 November 2014.

Ethical Approval: Approved by the Department of Obstetrics and Gynecology, College of Medicine, University of Dammam, Saudi Arabia.

REFERENCES

- 1. Holschneider CH. Surgical Diseases and Disorders in Pregnancy. In: DeCerney A, Nathan L, editors. Current Obstetrics and Gynecology Diagnosis and Treatment. New York: McGraw-Hill; 2003. p. 459-60.
- 2. Mancuso A, Broccio G, Angio LG, et al. Adnexal Torsion in Pregnancy. Acta Obstet Gynecol Scand 1997; 76(1):83-4.
- 3. Peña JE, Ufberg D, Cooney N, et al. Usefulness of Doppler Sonography in the Diagnosis of Ovarian Torsion. Fertil Steril 2000; 73(5):1047-50.
- 4. Bar-On S, Mashiach R, Stockheim D, et al. Emergency Laparoscopy for Suspected Ovarian Torsion: Are we too Hasty to Operate? Fertil Steril 2010; 93(6):2012-5.
- 5. Mage G, Canis M, Manhes H, et al. Laparoscopic Management of Adenexal Torsion. A Review of 35 Cases. J Reprod Med 1989; 34(8):520-4.
- 6. Houry D, Abbot JT. Ovarian Torsion: A Fifteen Year Review. Ann Emerg Med 2001; 38(2):156-9.
- 7. Webb EM, Green GE, Scoutt LM. Adnexal Mass with Pelvic Pain. Radiol Clin North Am 2004; 42(2):329-48.
- 8. Beaunoyer M, Chapdelaine J, Bouchard S, et al. Asynchronous Bilateral Ovarian Torsion. J Pediatr Surg 2004; 39(5):746-9.
- 9. Mordehai J, Mares AJ, Barki Y, et al. Torsion of Uterine Adnexa in Neonates and Children: A Report of 20 Cases. J Pediatr Surg 1991; 26(10):1195-9.
- 10. Parelkar SV, Mundada D, Sanghvi BV, et al. Should the Ovary Always be Conserved in Torsion? A Tertiary Care Institute Experience. J Pediatr Surg 2014; 49(3):465-8.