

Medical Quiz

Saeed Alhindi, MD, CABS, FRCSI*

A nine-month-old male patient presented with abdominal swelling on the left flank region since birth. The patient is known to have meningomyelocele which was repaired soon after birth.

Look at the picture below and answer the following questions.



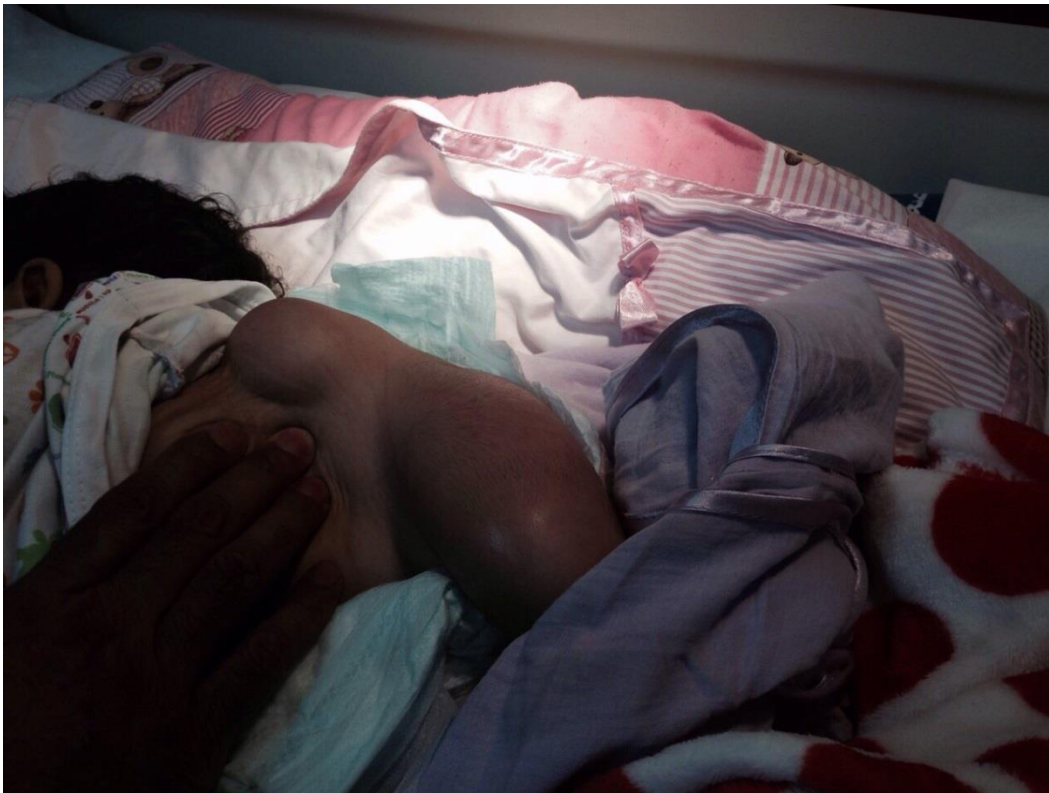

Q1. Describe the findings in this patient and mention the most likely content of this swelling.

Q2. What is the diagnosis?

Answers on page No 276

* Assistant Professor, AGU
Consultant Pediatric Surgeon
Department of Surgery
Salmaniya Medical Complex
Kingdom of Bahrain
Email: sjalhindi@gmail.com