

## Medical Quiz

Saeed Alhindi, MD, CABS, FRCSI\*

Two hours old female baby a product of normal vaginal delivery was born at a local maternity health center. Prenatal ultrasound did not detect any abnormal findings. Look at the picture of the infant below and answer the following questions.



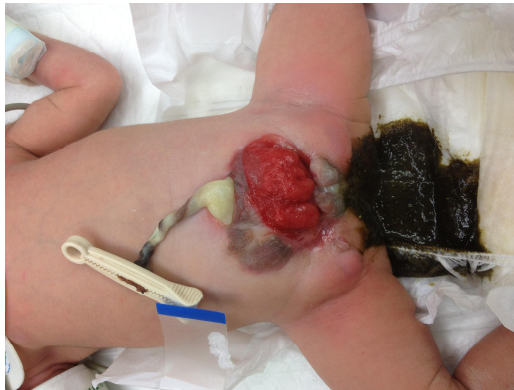

- Q1.** Describe the findings.
- Q2.** What are the initial steps in management of this case?
- Q3.** What is the diagnosis?

Answers on page No. 11 ..

---

\* Assistant Professor of Surgery, Arabian Gulf University  
Consultant Pediatric Surgeon  
Salmaniya Medical Complex  
Kingdom of Bahrain  
Email: [sjalhindi@gmail.com](mailto:sjalhindi@gmail.com); [sjalhindi@yahoo.com](mailto:sjalhindi@yahoo.com)