Medical Quiz

Majeed Al Shammasi M.D* Hakima Al Hashimi**

Forty-four year old female, diabetic on diet control, presented to the accident and emergency department of Salmaniya Medical Complex complaining of post prandial greenish vomitus and constipation for the past eight days. She gave a history of previous surgery for ovarian cystectomy 10 days ago. On examination, she had soft, non tender, distended abdomen, laparoscopic wound was seen. Her laboratory work up was unremarkable.

Abdominal x-ray showed dilated small bowel loops. The following imaging for evaluation was requested: Contrast enhanced CT Abdomen and Pelvis was done.

Figure 1

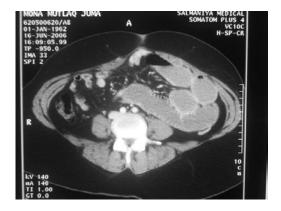

Figure 2

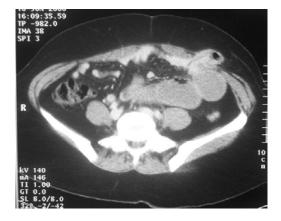

- **Q.1** What are the findings in the above figures?
- Q.2 What is the diagnosis of this case?
- **Q.3** List other causes for this condition.