

## Medical Quiz

Marwa Almeslemani, MBBS, Arab Board in Radiology\*  
Umesh J Nabar, DMRE, MD (RAD)\*\*

A twenty-year-old laborer presented with chest X-ray done for medical commission purpose. The patient looks healthy and had no significant event in his medical history. See the figure below and answer the following questions.



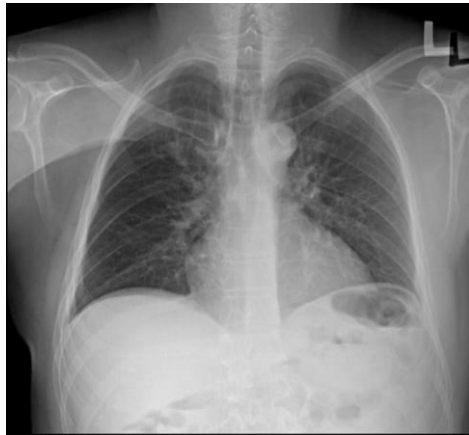

- Q1:** Name the X-ray view.  
**Q2:** Describe the findings.  
**Q3:** What is the diagnosis?

---

\* Chief Resident  
\*\* Consultant Radiologist  
Radiology Department  
Salmaniya Medical Complex  
Email: drmarwa2004@yahoo.com